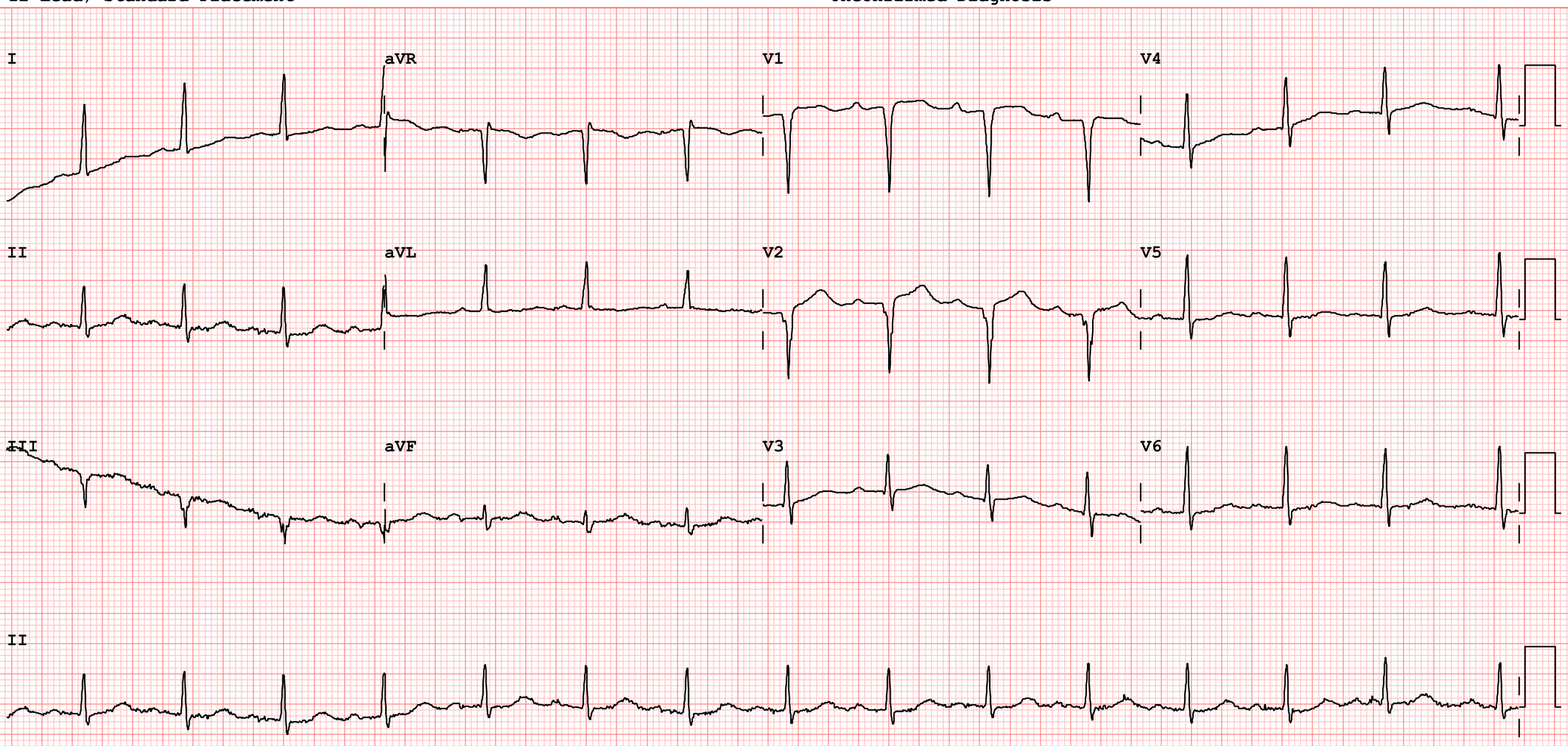
**VEPURI VENKATRAMAIAH** 24/05/2024 12:15:15

89 Years Male SRINIVASA HEART CENTRE,HNK,WGL.

| | | |
|---|---|---|
| Rate | 90 | . SINUS RHYTHM.....normal P axis, V-rate 50- 99 |
| RR | 667 | . ANTEROSEPTAL INFARCT, OLD.....Q >40mS, V1-V2 |
| PR | 209 | . NONSPECIFIC REPOL ABNORMALITY, LATERAL LEADS.....ST dep, T neg, I aVL V5 V6 |
| QRSD | 95 | . BASELINE WANDER IN LEAD(S) I,aVR,V1,V2,V3,V4,V5,V6 |
| QT | 382 | |
| QTcB | 468 | |
| QTcF | 437 | |
| --AXIS-- | | |
| P | 27 | |
| QRS | 0 | |
| T | 86 | |

- ABNORMAL ECG -

12 Lead; Standard Placement Unconfirmed Diagnosis




Device: Speed: 25 mm/sec Limb: 10 mm/mV Chest: 10.0 mm/mV F 60~ 0.15-150 Hz 100B CL P?